

Murat KORKMAZ<sup>1</sup>, Turgut AKGÜL<sup>2</sup>, Okan OZKUNT<sup>3</sup>, Kerim SARIYILMAZ<sup>3</sup>, Natig VALİYEV<sup>4</sup>, Fatih DİKİCİ<sup>3</sup>

<sup>1</sup>MD, Surgeon of the Orthopaedics and Traumatology, Department of Orthopedics and Traumatology, Ministry of Health Şişli Etfal Hamidiye Training and Research Hospital, İstanbul.

<sup>2</sup>MD, Surgeon of the Orthopaedics and Traumatology, Istanbul University İstanbul Faculty of Medicine Department of Orthopedics and Traumatology

<sup>3</sup>Ass. Prof., Surgeon of the Orthopaedics and Traumatology Department of Orthopedics and Traumatology, Acıbadem, Atakent University Hospital, Istanbul, Turkey

<sup>4</sup>MD, Surgeon of the Orthopaedics and Traumatology Department of Orthopedics and Traumatology, Acıbadem Maslak Hospital, İstanbul, Turkey.

Address: Op. Dr. Murat Korkmaz, Sisli Etfal Hamidiye Training and Research Hospital, Halaskargazi St. Sisli/Istanbul Tel: 0536 4305266 E-mail: mrtmkz@gmail.com Received: 1st October, 2014. Accepted: 11th December, 2014.

#### SHORT-SEGMENT PEDICLE SCREW FIXATION INCLUDING PEDICLE SCREW AT THE FRACTURED LEVEL FOR TREATMENT OF UNSTABLE THORACOLUMBAR FRACTURES

STABİL OLMAYAN TORAKOLOMBER VERTEBRA KIRIKLARINDA KIRIK SEVİYEYE PEDİKÜLER VİDA FIKSASYONU İLE KISA SEGMENT FIKSASYON SONUÇ

#### SUMMARY:

**Background Data:** Short segment pedicle screw fixation with additional pedicle screws at the fractured level improves stability and provides better correction of deformity. This surgical technique allows anterior column support through indirect reduction.

**Purpose:** The aim of this study was to evaluate the effect of short-segment posterior fixation including pedicle screw at the fractured vertebra.

**Materials-Methods:** Between 1997 and 2013, 25 patients who had treated for unstable thoracolumbar vertebra fracture with using pedicle screw at the fractured level were reviewed retrospectively. All patients evaluated by radiographs, computed tomography and magnetic resonance. Local kyphosis, anterior and posterior wall height were studied on lateral X-ray preoperatively and postoperatively. Functional outcome and pain were assessed by Oswestry Disability Index (ODI) and visual analog scale (VAS) scores. The unpaired Student's t-test and Mann Whitney U test and also, SPSS v.20.0 (SPSS Inc., Chicago, IL, USA) were used for statistical analyses.

**Results:** In this study, the mean age was 52 (20-84). The most common injured area was thoracolumbar spine (%75) and L1 was the most commonly affected vertebra (%43). Preoperative mean anterior wall height was 19 mm (12-27 mm) and posterior wall height was 29 mm (17-38 mm). Postoperative anterior wall height was 27 mm (16-36mm) and posterior wall height was 31 mm (19-38 mm). The mean local kyphosis angle was decreased from 17 degree (8-26 degree) to 2.7 degree (-7.9 degree). Statistically, increase of anterior corpus height and decreasing of the local kyphosis angle have a significant difference (p<0.05). Laminectomy and posterior wall height did not have a significant difference between pre- or postoperatively (p>0.05). The mean VAS score was 2.2 (0-7) and the mean Oswestry score was 9.8 (3-24).

**Conclusion:** Short-segment pedicle screw fixation with pedicle screw at the fractured level is a safe and effective surgical method for unstable thoracolumbar fractures through improves stability and provides anterior column support.

Key words: short-segment pedicle fixation, intermediate screw, thoracolumbar fracture

Level of Evidence: Retrospective clinical study, Level III

#### ÖZET:

**Giriş:** Kırık vertebranın pedikül vidası ile enstrümante edildiği kısa seviyeli posterior tespit, stabiliteyi arttırıcı etki gösterir ve deformitede daha belirgin düzelme sağlar. Son yıllarda ön plana çıkan bu teknik omurganın ön kolonunun indirek olarak destekleme prensibine dayanır.

**Amaç:** Bu çalışmamızda kısa segment posterior tespiti ile birlikte yapılan kırık vida enstrümentasyonunun etkinliğini değerlendirmeyi amaçladık.

**Materyal-Metod:** 1997-2013 yılları arasında stabil olmayan torakolomber omurga kırığı nedeniyle kırık segment enstrümentasyonun da dahil edildiği kısa segment posterior tespit yapılan 25 hasta retrospektif olarak çalışmaya dahil edildi. Hastalar radyolojik olarak direk grafi, bilgisayarlı tomografi ve MR ile değerlendirildi. Ameliyat öncesi ve sonrası lateral grafilerle bölgesel kifoz, omurga cisminin ön ve arka duvar yükseklikleri ölçüldü. Hastalar fonksiyonellik ve ağrı açısından Oswestry Disability Index (ODI) ve visual analog scale (VAS) ile değerlendirildi. Elde edilen değerler Student T-testi (unpaired T-testi) ve Mann Whitney U ile analiz edildi ve istatistiksel anlamlılık değeri % 95 güven aralığı için p<0.05 olarak kabul edildi.

**Sonuçlar:** Çalışmamızda ortalama yaş 52 (20-84) idi. En sık yaralanan bölge torakolomber bölge (% 75) ve en sık yaralanan vertebra ise L1 vertebra idi (% 43). Ameliyat öncesi ortalama omurga ön duvar yüksekliği 19 mm (12-27 mm) ve arka duvar yüksekliği 29 mm (17-38 mm) iken ameliyat sonrası ön duvar yüksekliği 27 mm (16-36 mm) ve arka duvar yüksekliği 31 mm (19-38 mm) idi. Ameliyat öncesi 17 derece (8-26 derece) olan ortalama bölgesel kifoz açısı, ameliyat sonrası 2.7 dereceye (-7-9 derece) geriledi. Ameliyat sonrasında vertebra ön duvar yüksekliğindeki artış ve bölgesel kifoz açısındaki azalma istatistiksel olarak anlamlıydı (p<0.05). Bununla birlikte, laminektomi ve arka duvar yüksekliğindeki değişiklikler istatistiksel olarak anlamlı değildi (p>0.05). Hastaların ortalama VAS skoru 2.2 (0-7) ve ortalama ODI skoru 9.8 (3-24) idi.

Çıkarımlar: Kırık vertebra enstrümentasyonunun da dâhil edildiği kısa seviye posterior tespit indirek ön kolon desteği sağlaması ve stabiliteyi arttırması nedeniyle instabil torakolomber omurga kırıklarında etkili ve güvenilir bir cerrahi yöntemdir.

Anahtar Kelimeler: Kısa segment enstrümantasyon, intermediet vida, torakolomber kırıklar

Kanıt Düzeyi: Retrospektif klinik çalışma, Düzey III

# **INTRODUCTION:**

Spine fractures are serious injuries and usually associated with other major organ system injuries such as bone fractures, head trauma, pulmoner and abdominal injuries<sup>19</sup>. Also %4,5 of patients have noncontiguous vertebral injuries<sup>5</sup>. These fractures are usually caused by high-energy trauma such as fall from height or car crash. Approximately 75 % of fractures are seen in the thoracic and lumbar regions, also thoracolumbar junction is the most common injury site<sup>8,15</sup>. Complet neurological injury occurs in 20 % of patients and incomplete neurological injury occur in 15 % of patients<sup>25</sup>.

The goal of the treatment in vertebral fractures are to maintain spinal stability and alignment with preserving neurological function, However, the management of the treatment is still under debate, such as surgical versus conservative treatment, timing of surgery, preference of surgical technique<sup>13, 24</sup>. Several surgical techniques had been introduced in the literature. There is no consensus on surgical treatment modalities as anterior, posterior, or combined approach<sup>9, 30</sup>.

Short segment spinal instrumentation became a popular surgical procedure with using posterior pedicle screw fixation. That is provided better correction of deformity, greater stability that allowed early mobilization<sup>1,16</sup>. Despite these advantages of this surgical technique, it has been associated with loss of reduction and implant failure in some cases<sup>1,18</sup>. Recently, some authors have suggested that inserting pedicle screw at the level of fractured vertebra in a short-segment construct may prevent too early failure and help to improve biomechanical stability<sup>3,17</sup>.

This study evaluates the hypothesis that short segment fusion using pedicle screw combined with additional screw at the level of the fracture vertebra via posterior approach is enough to reduction of vertebral height safely.

## **MATERIAL AND METHODS:**

We retrospectively evaluated 25 patients (7 females and 18 males) who had undergone short-segment posterior construct with pedicle screws adding index level instrumentation between 1997 and 2013. Patients who have vertebra fracture below T12 were included to study. Patients with vertebra height compression lower than 25% were excluded from the study because of given false results to asses' reduction value. Also patients operated via anterior or combined surgery or used hook were excluded from the study.

Neurological status were classified according to ASIA (American Spinal Injury Association) scale 20 patients were neurologically intact (ASIA E), 3 had incomplete deficit (ASIA B, C, D) and 2 had complete neurologic deficit (ASIA A) Standart prophylactic methylprednisolone treatment were applied for the patients with neurologic deficit.

All patients were preoperatively evaluated by radiographs, computed tomography and magnetic resonance, local kyphosis angle by the Cobb method, anterior and posterior wall height were studied on lateral X-ray that taken at preoperatively and control. Patients with neurologic deficit and unstable fractures including injury to posterior ligament complex, >50% loss of vertebral body height, spinal canal compromise great than 40% and >25% kyphosis were treated through this surgical method<sup>20</sup>. The patients' functional outcome and pain were assessed by Oswestry Disability Index (ODI) and visual analog scale (VAS) scores. The unpaired Student's t-test was used for comparison of quantitative results with normal distribution, Mann Whitney U test for results where a normal distribution was rejected. P values of less than 0.05 were considered significant. SPSS v.20.0 (SPSS Inc., Chicago, IL, USA) was used for statistical analyses.

#### **Surgical Procedure:**

All of the patients were operated using a standart posterior midline approach in prone position under general anesthesia. After confirming the fractured vertebra with fluoroscopy following by subperiostal dissection were applied without damage interspinous or supraspinous ligaments. Proximal facet were protected to prevent proximal junctional kyphosis. Pedicle screws were inserted upper and lower vertebra and also fractured vertebra using freehand technique. All screw replacement confirmed radiologically. The intermediate screws were inserted bilaterally if the pedicle walls were intact that evaluated with CT. We used 6,5 mm diameter titanium poliaxial pedicle screws for lumbar region and T12 vertebra and 5,5 mm diameter titanium poli-axial pedicle screws for upper segments. Spongiosus allograft were used for posterolateral fusion.

## **RESULTS:**

In this study, 25 patients with mean age was 52 (20-84) was reviewed. 3 patients underwent short posterior pedicle screw fixation including fractured level through one level above and one level below pedicle screw instrumentation and also, other patients treated through 2 level above and one level below. The most common injured area was thoracolumbar spine (75%) and L1 was the most commonly affected vertebra (43%). 6 T-12 fractures, 12 L-1 fractures, 2 L-2 fractures, 3 L-3 fractures and 2 L-4 fractures.

Preoperative radiological parameter that was measured on the lateral X-ray, the mean anterior wall height was 19 mm (12-27 mm) and posterior wall height was 29 mm (17-38 mm). Postoperative radiological value anterior wall height was 27 mm (16-36mm) and posterior wall height was 31 mm (19-38 mm). The mean local kyphosis angle was decreased from 17 degree (8-26 degree) to 2.7 degree (-7,9 degree) (Figure-1 and 2).

According to the statistical analysis, increase of anterior corpus height and decreasing of the local kyphosis angle have a significant difference (p<0.05). Laminectomy and posterior wall height did not have a significant difference between preor post-operatively (p>0.05) (Figure-3).

deficit (n: 3) improved to ASIA E. However patients (n: 2) with complete neurologic deficit (ASIA A) did not show any neurologic recovery (Figure-4).

The mean VAS score was 2.2 (0-7) and the mean Oswestry score was 9.8 (3-24). All patients with incomplete neurological

During the final follow-up, all the patients were observed to union at fractured vertebra. Also there was any implant related complication during follow-up. There were 2 superficial wound infection which healed by antibiotics treatment. However, any deep wound infection was not seen (Figure-5).

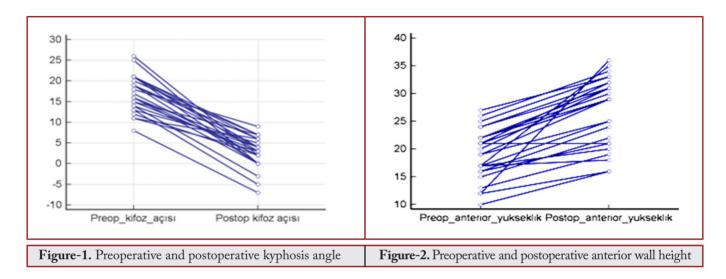

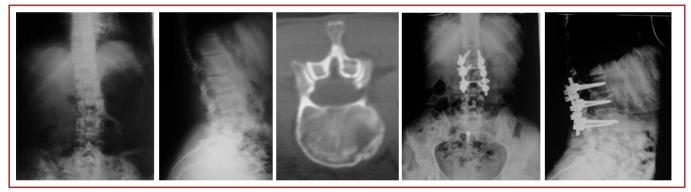

Figure-3. 53 years old patient with L2 vertebra fracture treated with one level above and level below instrumentation using pedicle screw at fractured vertebra

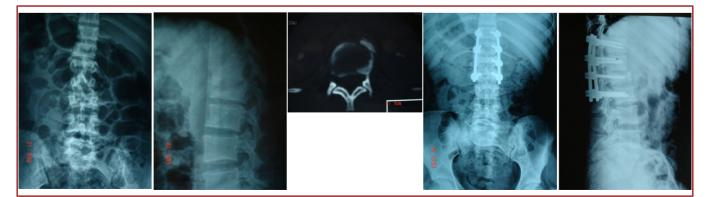

Figure-4. 27 years old patient with L1 vertebra fracture treated with two level above and one level below instrumentation using pedicle screw at the fractured level

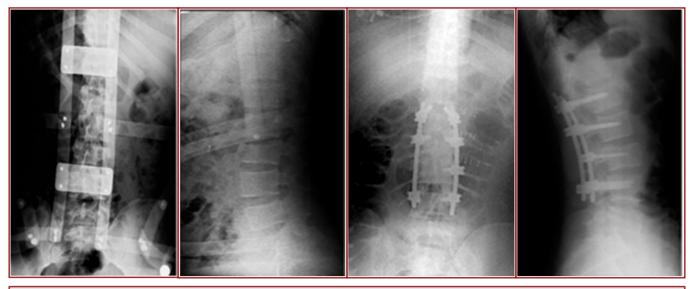

Figure-5. 23 years old patient with L3 vertebra fracture treated with two level above and one level below instrumentation using pedicle screw at the fractured level

#### **DISCUSSION:**

Several treatment options have been described for thoracolumbar vertebra fractures include anterior, posterior, or combined fixation techniques<sup>4,26,28,31</sup>. Also, short segment posterior stabilization is a preferable method for stabilizing the unstable thoracolumbar fractures through less surgical dissection, decreased blood loss and surgical time<sup>11,32</sup>. Even though this technique is popular, several authors have suggested that this procedure associated with unacceptable results including loss of reduction and implant failure depends on inadequate anterior column support and increasing anterior vertebral stress on each pedicle screws<sup>27,30</sup>. To support anterior part of the vertebra several technique was described as transpedicular grafting or vertebroplasty<sup>1,7</sup>. An alternative method is to use longer segmental instrumentation to reduce the stress on each pedicle screws. Nevertheless, this procedure have some disadvantages such as longer operation time, more bleeding, remaining less motion segments<sup>21,23</sup>.

In a cadaveric biomechanical study, Norton et al compared long versus short segment instrumentation by using pedicle screws for unstable thoracolumbar fractures and they suggested that long segment instrumentation is more rigid than short segment instrumentation<sup>22</sup>. Similarly, Tezeren et al demonstrated that long segment instrumentation is more effective than short segment instrumentation for management of thoracolumbar fractures in their retrospective clinical study. They suggested that short segment instrumentation would have been more successful when two above and two below pedicle screw were used<sup>29</sup>. However, Baaj et al suggested that even though long segment instrumentation provides more stability than short segment constructs, insertion pedicle screw at the level of fracture to short segment construct improves stability<sup>2</sup>. Also, Dick et al reported that additional insertion of pedicle screws at the fractured level improve biomechanical stability through supporting anterior column and diminishing stress on each pedicle screws as a popular method of stabilization for unstable thoracolumbar fractures<sup>10</sup>. However, Mahar et al found that short segment pedicle screw fixation with screw at the level of fracture improves biomechanical stability during axial rotation but not during flexion, extension or lateral bending in a cadaveric biomechanical study. The advantages of this procedure include easier operation, short surgery time, less soft tissue dissection and blood loss and finally less morbidity<sup>17</sup>.

In the literature, kyphosis correction after surgery with shortposterior fixation without pedicle screw at the level of fractured vertebra was from 6 degree to 15 degrees. Also, kyphosis correction degree was decreased at follow-up<sup>6,7,17</sup>. Author reported that kyphosis correction loss was related amount of bony communication, fracture displacement and amount of correction of kyphotic deformity<sup>14</sup>. Loss of correction degree on kyphosis angle was better in patients operated with posterior short fixation addition of pedicle screws at the level of fracture<sup>12</sup>. In our study, the mean initial kyphosis correction was 15 degrees after surgery additional insertion of pedicle screw at the fractured vertebra.

In conclusion, short posterior fixation with pedicle screws at the fractured level is one of the effective method for treatment of unstable thoracolumbar fractures, which can improve the stability, maintain the reduction through provide anterior column support and indirect reduction and also achieve better outcomes. This method has advantages such as short operation time, less soft tissue dissection and blood loss, and also less morbidity. In our opinion, this surgical technique can be used for treatment of unstable thoracolumbar fractures to prevent complications including loss of reduction and implant failure.

#### **REFERENCES:**

- 1. Alanay A, Acaroglu E, Yazici M, Oznur A, Surat A. Short-segment pedicle instrumentation of thoracolumbar burst fractures: does transpedicular intracorporeal grafting prevent early failure? *Spine* 2001; 26: 213-217.
- 2. Pmrasyjsu AAB. Biomechanical advantage of the indexlevel pedicle screw in unstable thoracolumbar junction fractures. *J Neurosurgery Spine* 2011; 14(2): 192-197.
- 3. Anekstein Y, Brosh T, Mirovsky Y. Intermediate screws in short segment pedicular fixation for thoracic and lumbar fractures: a biomechanical study. *J Spinal Dis Tech* 2007; 20: 72-77.
- 4. Been HD, Bouma GJ. Comparison of two types of surgery for thoraco-lumbar burst fractures: combined anterior and posterior stabilisation vs. posterior instrumentation only. *Acta neurochirurgica.* 1999; 141: 349-357.
- Calenoff L, Chessare JW, Rogers LF, Toerge J, Rosen JS. Multiple level spinal injuries: importance of early recognition. *AJR*. *Am J Roentgen* 1978; 130: 665-669.
- 6. Carl AL, Tromanhauser SG, Roger DJ. Pedicle screw instrumentation for thoracolumbar burst fractures and fracture-dislocations. *Spine* 1992; 17: S317-324.
- Cho DY, Lee WY, Sheu PC. Treatment of thoracolumbar burst fractures with polymethyl methacrylate vertebroplasty and short-segment pedicle screw fixation. *Neurosurgery* 2003; 53: 1354-1360; discussion: 1360-1351.
- Dai LY, Yao WF, Cui YM, Zhou Q. Thoracolumbar fractures in patients with multiple injuries: diagnosis and treatment-a review of 147 cases. *J Trauma* 2004; 56: 348-355.
- Danisa OA, Shaffrey CI, Jane JA, Whitehill R, Wang GJ, Szabo TA, Hansen CA, Shaffrey ME, Chan DP. Surgical approaches for the correction of unstable thoracolumbar burst fractures: a retrospective analysis of treatment outcomes. *J Neurosurgery*. 1995; 83: 977-983.
- Dick JC, Jones MP, Zdeblick TA, Kunz DN, Horton WC. A biomechanical comparison evaluating the use of intermediate screws and cross-linkage in lumbar pedicle fixation. *J Spinal Dis* 1994; 7: 402-407.
- Dong YL, Peng MX, Huang YJ, Lin LX, Tang CX, Yang GJ. (Surgical treatment of thoracolumbar fractures using reduction and short-segment pedicle screw at the fracture level with the approach through para-vertebral muscles). *Zhongguo Gu Shang* 2012; 25: 834-837.

- 12. Farrokhi MR, Razmkon A, Maghami Z, Nikoo Z. Inclusion of the fracture level in short segment fixation of thoracolumbar fractures. *Eur Spine J* 2010; 19: 1651-1656.
- 13. Gnanenthiran SR, Adie S, Harris IA. Nonoperative versus operative treatment for thoracolumbar burst fractures without neurologic deficit: a meta-analysis. *Clin Orthop Rel Res* 2012; 470: 567-577.
- 14. Gun-Woo Kim MD, Jae-Won Jang, M.D., Hyuk Hur, M.D., Jung-Kil Lee, M.D., Jae-Hyoo Kim, M.D., and Soo-Han Kim, M.D. Predictive Factors for a Kyphosis Recurrence Following Short-Segment Pedicle Screw Fixation Including Fractured Vertebral Body in Unstable Thoracolumbar Burst Fractures. *J Korean Neurosurg Soc* 2014; Sep 2014; 56(3): 230–236.
- Hu R, Mustard CA, Burns C. Epidemiology of incident spinal fracture in a complete population. *Spine* 1996; 21: 492-499.
- Kramer DL, Rodgers WB, Mansfield FL. Transpedicular instrumentation and short-segment fusion of thoracolumbar fractures: a prospective study using a single instrumentation system. *J Orthop Trauma*. 1995; 9: 499-506.
- 17. Mahar A, Kim C, Wedemeyer M, Mitsunaga L, Odell T, Johnson B, Garfin S. Short-segment fixation of lumbar burst fractures using pedicle fixation at the level of the fracture. *Spine* 2007; 32: 1503-1507.
- McLain RF, Sparling E, Benson DR. Early failure of short-segment pedicle instrumentation for thoracolumbar fractures. A preliminary report. *J Bone Joint Surg* 1993; 75-A: 162-167.
- 19. Meyer PR, Sullivan DE. Injuries to the spine. *Emer Med Clin North Am.* 1984; 2: 313-329.
- 20. Mikles MR, Stchur RP, Graziano GP. Posterior instrumentation for thoracolumbar fractures. J Am Acad Orthopn Surg 2004; 12: 424-435.
- 21. Muller U BU, Sledge J. Treatment of thoracolumbar burst fractures without neurologic deficit by indirect reduction and posterior instrumentation: bisegmental stabilization with monosegmental fusion. *Eur Spine J* 1999; 8: 284–289.
- 22. Norton RP, Milne EL, Kaimrajh DN, Eismont FJ, Latta LL, Williams SK. Biomechanical analysis of four-versus six-screw constructs for short-segment pedicle screw and rod instrumentation of unstable thoracolumbar fractures. *Spine J* 2014; 14: 1734-1739.
- 23. Parker JW, Lane JR, Karaikovic EE, Gaines RW. Successful short-segment instrumentation and fusion for thoracolumbar spine fractures: a consecutive 41/2-year series. *Spine* 2000; 25: 1157-1170.

- 24. Reinhold M, Knop C, Beisse R, Audige L, Kandziora F, Pizanis A, Pranzl R, Gercek E, Schultheiss M, Weckbach A, Buhren V, Blauth M. Operative treatment of 733 patients with acute thoracolumbar spinal injuries: comprehensive results from the second, prospective, Internet-based multicenter study of the Spine Study Group of the German Association of Trauma Surgery. *Eur Spine J* 2010; 19: 1657-1676.
- 25. Riggins RS, Kraus JF. The risk of neurologic damage with fractures of the vertebrae. *J Trauma* 1977; 17: 126-133.
- 26. Sasso RC, Best NM, Reilly TM, McGuire RA, Jr. Anterioronly stabilization of three-column thoracolumbar injuries. *J Spinal Dis Tech 2005*; 18 Suppl: S7-14.
- 27. Shen WJ, Liu TJ, Shen YS. Nonoperative treatment versus posterior fixation for thoracolumbar junction burst fractures without neurologic deficit. *Spine* 2001; 26: 1038-1045.
- 28. Tasdemiroglu E, Tibbs PA. Long-term follow-up results of thoracolumbar fractures after posterior instrumentation. *Spine* 1995; 20: 1704-1708.

- 29. Tezeren G, Kuru I. Posterior fixation of thoracolumbar burst fracture: short-segment pedicle fixation versus longsegment instrumentation. *J Spinal Dis Tech* 2005; 18: 485-488.
- 30. Verlaan JJ, Diekerhof CH, Buskens E, van der Tweel I, Verbout AJ, Dhert WJ, Oner FC. Surgical treatment of traumatic fractures of the thoracic and lumbar spine: a systematic review of the literature on techniques, complications, and outcome. *Spine* 2004; 29: 803-814.
- Wood KB, Bohn D, Mehbod A. Anterior versus posterior treatment of stable thoracolumbar burst fractures without neurologic deficit: a prospective, randomized study. J Spinal Dis Tech 2005; 18 Suppl: S15-23.
- 32. Yong-Jie G, Yong H, Ma WH, Xu RM. (Treatment of thoracolumbar vertebral fractures with posterior short segmental pedicle screw fixation and pedicle screw at the fracture level). *Zhongguo gu shang* 2010; 23: 264-267.