



## A PIONEER OF SPINE AND MEDULLA SPINALIS SURGERY: PROF. NURHAN AVMAN, M.D.

*OMURGA VE OMURİLİK CERRAHİSİNDE BİR ÖNCÜ:  
PROF. DR. NURHAN AVMAN*

Sait NADERİ<sup>1</sup>,  
Şükrü ÇAĞLAR<sup>2</sup>

### **SUMMARY:**

Dr. Nurhan Avman (1928–1988) worked in the Neurosurgery Department of Hacettepe University between 1960 and 1965, and in the Neurosurgery Department of Ankara University between 1965 and 1988.

Dr. Avman not only established modern neurosurgery and microsurgery in Turkey, but succeeded in carrying out many contemporary spine and spinal cord procedures. He was a pioneer of many novel spine interventions in Turkey.

In this article, Dr. Avman's spine and spinal cord surgery-related studies will be reviewed.

**Key words:** History, Nurhan Avman, spinal cord surgery, spine surgery, history

**Level of Evidence:** Biography, Level V

### **ÖZET:**

Dr. Nurhan Avman (1928-1988), 1960-1965 yılları arasında Hacettepe Üniversitesi, 1965- 1988 arasında ise Ankara Üniversitesi Tıp Fakültesi Nöroşirürji Anabilim Dalında görev yapmıştır. Dr. Avman çalıştığı dönemde boyunca modern nöroşirürji ve mikrocerrahının gelişiminde etkin rol oynamakla kalmamış, günün koşullarına uygun omurga ve omurilik cerrahi girişimleri de uygulamış, bu girişimlerin bazlarında ülkemizde öncülük etmiştir. Bu çalışmada Dr. Avman'ın omurga ve omurilik ile ilgili çalışmaları gözden geçirilecektir.

**Anahtar Sözcük:** Nurhan Avman, omurga cerrahisi, omurilik cerrahisi, tarih

**Kanıt Düzeyi:** Biyografi, Düzey V

<sup>1</sup>Ümraniye Training and Research Hospital, Neurosurgery Clinic, İstanbul.

<sup>2</sup>Ankara University Medicine School, Neurosurgery Department, İstanbul

**Address:** Dr. Sait Naderi,  
Ümraniye Training and Research  
Hospital, Neurosurgery Clinic,  
İstanbul.

**Tel.:** 0532 2621318

**E-mail:** saitnaderi@yahoo.com

**Received:** 1st November, 2012

**Accepted:** 13th November, 2012

## INTRODUCTION:

In Turkey, the history of spinal and medulla spinalis surgery is quite old. In the 19th century, a laminectomy performed on a Pott case by Cemil Paşa is accepted as the first spinal surgery<sup>25</sup>. While similar surgeries were being performed by general surgeons until the 1920s, the first spinal cord tumor approach was performed by Dr. Abdulkadir Cahit in 1924, and the first spinal fusion was carried out by Dr. Mim Kemal in 1925. These initiatives were accepted as turning points of spinal surgery<sup>27,28</sup>. In the 1940s, in particular, congenital stenosis studies by Dr. Sarpyener had worldwide repercussions<sup>30</sup>. Since the 1960s, spinal surgery has begun to be performed by neurosurgeons and orthopedists<sup>29</sup>. The development of spinal surgery in Turkey is parallel to the development worldwide<sup>32</sup>.

In 1960, Dr. Nurhan Avman returned from America and began to work in Hacettepe. He was interested in spinal and medulla spinalis surgery within the context of general neurosurgery, and was the pioneer of many applications. The aim of this article is to focus on Dr. Avman's studies on spinal and medulla spinalis surgery, on the 25<sup>th</sup> anniversary of his death.

## BIOGRAPHY OF DR. NURHAN AVMAN:

Nurhan Avman (1928–1988) was born in Tekirdağ in 1928 (Figure-1). After completing his primary and secondary school education in various Anatolian cities, he graduated from the science department of Samsun High School in 1946 and went to Istanbul Medical School. Young Avman graduated from the Medical School of Istanbul University in 1952. After his military service, lasting until December 1953,

he went to America. Dr. Nurhan Avman trained in the USA between 1954 and 1960<sup>14</sup>.



**Figure-1.** Nurhan Avman (1928–1988).

Dr. Avman first worked as an intern in the surgical part of The American Hospital of Chicago, Chicago, Illinois for one year, and then as a general surgical assistant for one year. After that, he worked in The Lahey Clinic Neurosurgery Clinic, Mary Hitchcock Memorial Hospital and Veterans Administration Hospital, and worked as an Assistant Professor and Research Fellow in the Children's Hospital Boston and Brigham & Women's Hospital, part of the Harvard Medical Center<sup>14</sup>.

Dr. Avman worked in the Neurosurgery Clinic of Hacettepe University between 1960 and 1965 and became an Associate Professor in 1964. Prof. Dr. Avman played a major role in neurosurgery developing and becoming widespread in Turkey in this period.

# **SPINAL AND MEDULLA SPINALIS SURGERY APPLICATIONS OF DR. NURHAN AVMAN:**

While Dr. Avman was working in Hacettepe University between 1960 and 1965, he was interested in lumbar and cervical disc hernias, syringomyelia, basilar invagination and spinal cord trauma<sup>1,2,13,22,23,33</sup>. It can be seen in the publications from this period that myelography was used for diagnosis of lumbar disc hernia<sup>22</sup>. In an article he wrote, he focused on the reasons for failed disc surgery, and emphasized that no sign of hernias could be found by myelography in the foraminal and extraforaminal regions (Figure-2)<sup>1</sup>. Dr. Avman published a wide clinical series on lumbar discectomy that contained 295 cases in 1971<sup>13</sup>. In another study, Dr. Avman focused on the indications for disc surgery<sup>4</sup>.

Dr. Avman was the Head of the Department of Neurosurgery of the Medical School of Ankara University between 1965 and 1988. Dr. Avman died of a heart attack on 19 February 1988. Dr. Avman contributed to the training of more than 50 neurosurgeons during his working life.

In the late 1960s and early 1970s, in particular, it seems that he performed cervical and lumbar discography, which was popular during this period, on chosen cases (Figure-3,4,5)<sup>12</sup>.

In 1964, Dr. Cloward, invited by Dr. Avman, performed the first Cloward operation with Dr. Avman in Ankara. This was the first Cloward operation in Turkey<sup>24,26,30,31</sup>. Although Dr. Avman was the first surgeon to perform the Cloward operation in Turkey, he used this approach for limited cervical discs, mostly for cervical trauma<sup>2,19</sup>. In the 1970s and 1980s, it seems that the Cloward operation was mostly performed for cervical trauma, depending on the situation. Fixation was performed with fiber by posterior

decompression if a posterior approach was indicated, and laminectomy was performed for thoracolumbar fractures<sup>21</sup>.

**Figure-2.** The publication in which Nurhan Avman evaluated surgical treatments for disc hernias.

*A. Ü. Tip Fakültesi Nöroloji Kliniği*

### DISKOGRAFI VE DISKOGRAFİNİN NÖROŞİRÜJİDEKİ YERİ

Dr. Konuralp Başol \*      Dr. Teoman Cordan \*\*\*  
Dr. Yücel Kampalot \*\*      Dr. Nurhan Avman \*\*\*\*

Herni diskalı hastalarda cerrahi tedavinin etkinliği her seyden önce preoperatif devrede hastalığın teşhis ve tedavi yöntemini seçmesi ile mümkündür. Nöroşirjinin son yillardaki gelişmesine paralel olarak, herni diskal teşhisinde myelografi ve EMG'den sonra üçüncü surayı diskografi almaktadır.

Diskusların tetkikinde kullanılan direkt metod olan diskografi ilk defa Schmorl Enstitüsünde Jungsahn tarafından canlıarda, lumbal disklere tetkikinde kullanıldı (8). Daha sonra yine Lindblom iç-içe geçebilen iğnelerle servikal diskografiyi uyguladı.

Literatür tetkikinde, memleketimizde bugline kadar diskografi ile ilgili çalışma rastlamadık. Türkiye'de diskografinin ilk uygulanması olası nedeni ile diskografi ile ilgili çalışmalarımız ve bunun disk cerrahisindeki yerini belirten bu makaleyi takdim ediyoruz.

#### T E K N I K

Diskografi disk patolojilerinin sıklıkla görüldüğü servikal ve lumbal bölgelerdeki işlenmesi uygulamaktadır. Arkadan yapılan ponksiyonlarda içgenin kordon zedelemesini önlemek için median spinalis'in bulumundan lumbal bölgede yapılmaktedir. Servikal bölgelerde me-

\* A. Ü. Tip Fakültesi Nöroşirjii Kliniği Asistanı.  
\*\* A. Ü. Tip Fakültesi Nöroşirjii Kliniği Uzmanı Asistanı.  
\*\*\* A. Ü. Tip Fakültesi Nöroşirjii Kliniği Asistanı.  
\*\*\*\* A. Ü. Tip Fakültesi Nöroşirjii Kliniği Kürsü Profesörü.

*A. Ü. T. F. M. XXV. III. 49 - 187, 1972*

**Figure-3.** Publication on discography by Nurhan Ayman in 1972.



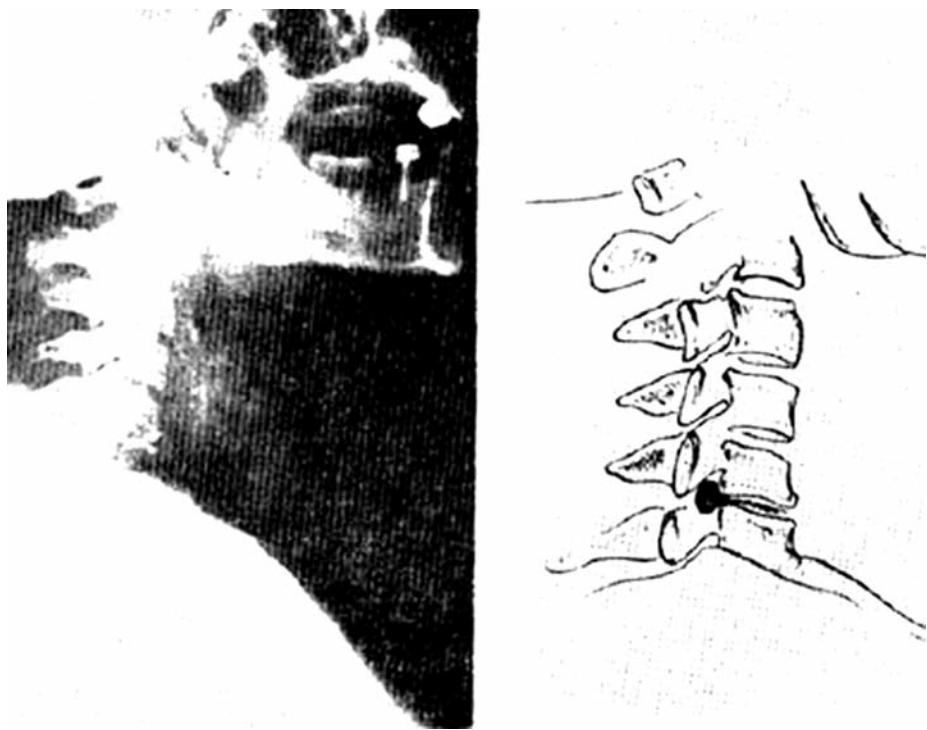

**Figure-4.** Images of cervical discography performed by Nurhan Avman.



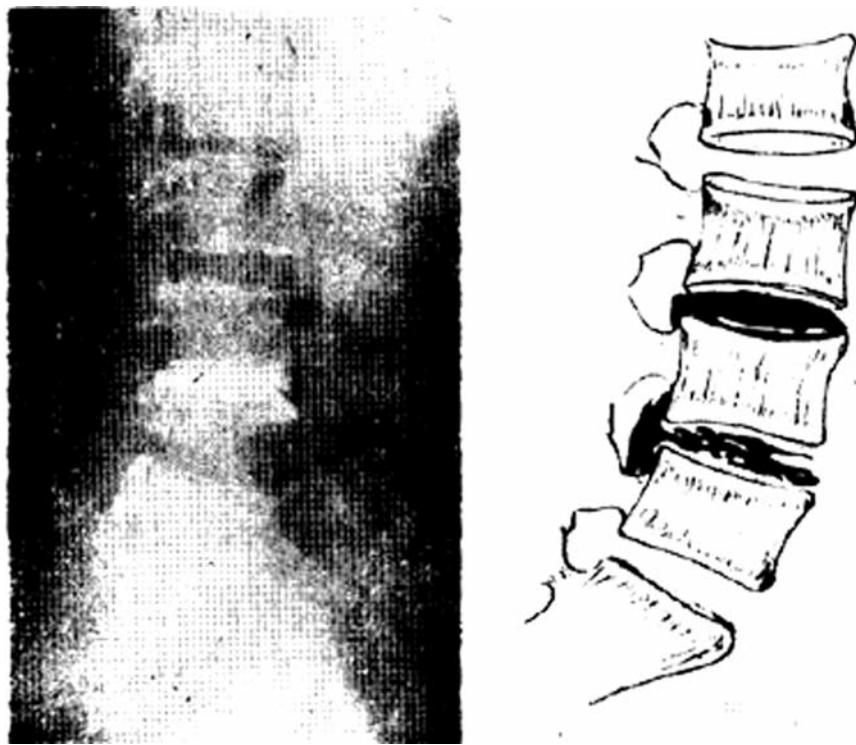

**Figure-5.** Images of lumbar discography performed by Nurhan Avman.

In Ankara University, where Dr. Avman was the head of the department, cervical discectomy with a posterior approach and the laminoforaminotomy technique in a sitting position had been applied for many years<sup>19</sup>. Similarly, surgeries cutting the dentate ligament were performed following laminectomy and durotomy, known as "Kahn surgery", for cervical spondylitic myelopathy.

Dr. Avman spent the period from 1965–1988 at Ankara University. After 1972, Dr. Avman began using microsurgery applications in Turkey for the first time. After that time, spinal surgery was performed by microsurgery<sup>5-11</sup>. After 1975, when microsurgery had begun to be used effectively, successful results were reported for spinal cord tumors and spinal cord AVM by a microtechnique<sup>15-18</sup>. In this period, interventions were carried out for many different spinal pathologies (Figure-6)<sup>16,20</sup>.

In 1976, Dr. Nurhan Avman published 184 tumor cases that received surgery between 1965 and 1974. In the same publication, Dr. Avman reported that he used microsurgery in seven surgical cases<sup>13</sup>.

One of the operations performed in this period was postero-antero-lateral medulla spinalis decompression carried out for Pott and spinal tumors<sup>3,4</sup>. Avman used the lateral approach for spinal tumors until the last days of his career. After the 1970s, Pott and spinal tumor surgical treatments were performed using this approach<sup>33</sup>.

## PUBLICATIONS OF DR. NURHAN AVMAN ABOUT SPINE AND MEDULLA SPINALIS SURGERY:

Although Prof. Dr. Avman had a career that mainly focused on brain tumors and cerebrovascular surgery, he also published many articles about spinal and medulla spinalis surgery<sup>26</sup>.

Reprinted from SURGICAL NEUROLOGY  
Vol. 4, No. 3, September 1975. Copyright © 1975, by Paul C. Healy & Associates.

### Vertebral Arteriography and Microsurgery in the Management of Dumbbell Cervical Neuromas

\* N. Avman, M.D., \* E. Ozkal, M.D., \*\* and A. Erdogan, M.D.\*\*

\*Professor, Chief of Neurosurgery Department; \*\*Residents in Neurosurgery, Ankara University Medical Faculty, Ankara, Turkey

Preoperative vertebral angiography is advised when the vertebral artery may be compromised by a large cervical neuroma. The surgical removal of this type of tumor, particularly when its foraminal extension involves the vertebral artery, is facilitated by the use of the operating microscope.

The vertebral arteries, by virtue of their unique anatomic relation to the cervical spinal foramina, may be encroached upon by large extramedullary dumbbell neuromas in the cervical spinal canal.<sup>1-4</sup> Recognizing the potential risk of vertebral artery interruption during the course of surgical removal, preoperative angiographic visualization of the vertebral arteries has been previously advocated.<sup>5,6,7,8,9</sup> The present report of the following two cases emphasizes the comprehensive and distorting effects of these tumors on the vertebral artery and the advantages of microsurgical techniques in removing the foraminal portion of the neuromas from the vertebral artery.

#### Case Reports

**Case 1:** A 26-year-old male was admitted to the clinic with a two-month history of quadriaparesis and difficulty in urination. One year prior to admission he noted the onset of numbness of the right hand,

Reprint requests:Nurhan Avman, M.D., Neurosurgery Department, Ankara University Tip Fak., Nişantaşı, Ankara, Turkey.  
Key Words: dumbbell arachnoidoma • vertebral artery • angiography • microsurgery • neuroma

soon followed by paresis of the right leg.

Neurological examination revealed a significant quadriparetic gait with spasticity of all deep tendon reflexes and clonus of the right lower leg. The abdominal reflexes were absent, the Hoffman and Babinski reflexes were positive on the right side. Hyporeflexia of the entire body up to C3 was documented but was more pronounced on the left side.

X-ray examination of the cervical spine revealed enlargement of the intervertebral foramina of C4 and C5 on the right side.

In spite of the involvement of the right vertebral artery by the tumor, no cerebral angiogram was dictated.

**Operation:** With the patient in the sitting position and under general anesthesia, a wide cervical laminectomy at C4-C5 was performed. The tumor presented both intra- and extra-durally. Employing the operating microscope, the in-

tradural portion of the tumor was first dissected from the spinal canal. After a right C4-C5 facetectomy, the foraminal portion of the tumor



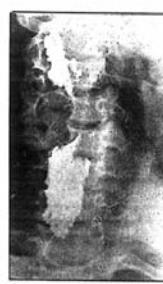

Fig. 1. Preoperative angiogram (Case 1). A large tumor mass compressing the spinal canal at the C4-C5 level in association with smooth bone destruction.

Surg. Neurol. • Vol. 4 • September 1975 327

**Figure-6.** Article by Nurhan Avman about the surgical treatment of Dumbbell cervical neuromas.

The most important articles are as follows:

1. **Avman N, Karadayı A:** Disk hernilerinin Cerrahi tedavisinin yetersiz kalmasının nedenleri üzerine. Ege Üniversitesi Tıp Fakültesi Mecmuası 4 (4): 425-426, 1965
2. **Karadayı A, Avman A:** Disk hernilerinin cerrahi tedavisinde negatif miyelografinin

- 
- değerlendirilmesi. Ege Üniversitesi Tıp Fakültesi Mecmuası 5 (1): 65-68, 1966
- Ankara Üniversitesi Tıp Fakültesi Mecmuası 26 (1): 53- 62, 1973
3. **Turgut Zileli, Nurhan Avman:** Syringomyeli. Nöropsikiyatri Arşivi, özel kongre arşivi ss 75-80, Eylül-Ekim 1966
  4. **Avman N, Karadayı A, Saveren M:** Servikal kord travmalarında anterior dekompreşyon ve füzyon (Cloward) ameliyatının yeri. Ankara Üniversitesi Tıp Fakültesi Mecmuası 23 (6): 1746-1753, 1970
  5. **Karadayı A, Avman N, Özdamar N:** Baziller impresyon (platybasia) teşhis ve tedavisi. Nöropsikiyatri Arşivi 7 (1): 1-10, 1970
  6. **Buharalı Z, Aşkın karadayı, Cordan T, Avman N:** Disk hernilerinin cerrahi tedavisi (cerrahi olarak tedavi edilen 295 vakanın değerlendirilmesi). Ankara Üniversitesi Tıp Fakültesi Mecmuası 24 (5): 910-919, 1971
  7. **Zileli T, Avman N:** Beş sene önce ameliyat edilen iki sirengomiyelia vakasının takibi. Nöropsikiyatri Arşivi 8 (Özel sayı): 219-223, 1971
  8. **Avman N, Saveren M, Arasıl E:** Spinal kordun stereotaksik cerrahisi. Ankara Üniversitesi Tıp Fakültesi Mecmuası 24 (5): 963-971, 1971
  9. **Başol K, Kanpolat Y, Cordan T, Avman N:** Diskografi ve diskografinin nöroşürjideki yeri. Ankara Üniversitesi Tıp Fakültesi Mecmuası 25 (3): 419-427, 1972
  10. **Avman N, Özdamar N:** Postero-antero-lateral medulla spinalis dekompreşyonu.
  11. **Avman N, Buharalı Z, Saveren M:** Disk hernilerinin cerrahi tedavi endikasyonları. Türkiye Ortopedi ve Travmatoloji Dergisi 1 (1): 61-71, 1973
  12. **Avman N, Özkal E, Erdoğan A:** Vertebral arteriography and microsurgery in the management of dumbbell cervical neurinomas. Surg Neurol 4 (3):327-329, 1975
  13. **Avman N, Tanyaş Y, Dinçer C:** Spinal kord tümörleri ve mikroteknik. Ankara Üniversitesi Tıp Fakültesi Mecmuası 29 (1-2): 79- 96, 1976
  14. **Avman N, Özkal E, Gökben B:** Spinal arteriovenöz malformasyon ve anevrizma. 13. Ulusal Psikiyatri ve Nörolojik Bilimler Kongresi Kitabı, 1977, Ankara, S: 290-295
  15. **Avman N, Özkal E, Şenveli E:** Spinal anjiomlar ve mikroteknik. Nöroloji 9 (1): 53-60, 1978
  16. **Avman N, Özkal E, Gökben B:** Aneurysm and arteriovenous malformation of the spinal cord. Surg Neurol 11 (1):5-6, 1979
  17. **Avman N, Özkal E, Erdoğan A:** Microsurgical removal of anterolateral spinal lesions. J Microsurg. 3 (3):176-179, 1982
  18. **Egemen N, Avman N, Gökalp H, Arasıl E, Kanpolat Y, Erdoğan A, Naderi S:** Spinal araknoiditler. Nöroloji 16 (1): 89-97, 1988

- 
- 19. Dinçer C, Avman N, Gökalp HZ, Arasıl E, Kanpolat Y, Erdoğan A, Taşçıoğlu A, Naderi S:** Pediatric spinal tumors: Turkish Neurosurgery, Suppl. 1: 17-19, 1989
- 20. Egemen N, Gökalp HZ, Avman N, Arasıl E, Kanpolat Y, Deda H, Naderi S, Ercengiz K:** Congenital spinal cord tumors: Turkish Neurosurgery, Suppl. 1: 20-22, 1989
- 21. Egemen N, Ertürk AR, Avman N, Gökalp HZ, Arasıl E, Kanpolat Y, Erdoğan A, Naderi S:** Spinal neurofibromas: Turkish Neurosurgery, Suppl. 1: 23-24, 1989
- 22. Egemen N, Avman N, Gökalp HZ, Arasıl E, Kanpolat, Ahmet Erdoğan, Sait Naderi:** Management of cervical radiculopathy: Turkish Neurosurgery, Suppl. 1: 42-43, 1989
- 23. Gökalp HZ, Avman N, Arasıl E, Erdoğan A, Naderi S, Balım T:** Servikal travmalarda tutum: Türk Nöroşirürji Dergisi Ek 1: 77-78, 1989
- 24. Avman N, Taşçıoğlu A, Egemen N, Naderi S:** Vertebral postero-antero-lateral dekompreşyon: Türk Nöroşirürji Dergisi Ek 1: 95-96, 1989
- 25. Egemen N, Avman N, Gökalp HZ, Arasıl E, Kanpolat Y, Erdoğan A, Taşçıoğlu A, Dinçer C, Naderi S, Doğan A:** Osteojenik kord basıları: Türk Nöroşirürji Dergisi Ek 1: 112-113, 1989

## **CONCLUSION:**

In conclusion, Dr. Avman not only contributed to modern neurosurgery and microsurgery in Turkey, but also made contributions to modern

spinal and medulla spinalis surgery. When Dr. Avman's applications of spine and medulla spinalis surgery and his publications are examined, it seems that he closely followed the recommendations in the literature of the time.

## **REFERENCES:**

1. Avman N, Karadayı A. Disk hernilerinin Cerrahi tedavisinin yetersiz kalmasının nedenleri üzerine. *Ege Üniversitesi Tıp Fakültesi Mecmuası* 1965; 4 (4): 425-426.
2. Avman N, Karadayı A, Saveren M. Servikal kord travmalarında anterior dekompreşyon ve füzyon (Cloward) ameliyatının yeri. *Ankara Üniversitesi Tıp Fakültesi Mecmuası* 1970; 23 (6): 1746-1753.
3. Avman N, Özdamar N. Postero-antero-lateral medulla spinalis dekompreşyonu. *Ankara Üniversitesi Tıp Fakültesi Mecmuası* 1973; 26 (1): 53-62.
4. Avman N, Buharalı Z, Saveren M. Disk hernilerinin cerrahi tedavi endikasyonları. *Türkiye Ortopedi ve Traumatoloji Dergisi* 1973; 1 (1): 61-71.
5. Avman N, Özkal E, Erdoğan A. Vertebral arteriography and microsurgery in the management of dumbbell cervical neurinomas. *Surg Neurol* 1975; 4 (3): 327- 329.
6. Avman N, Tanyaş Y, Dinçer C. Spinal kord tümörleri ve mikroteknik. *Ankara Üniversitesi Tıp Fakültesi Mecmuası* 1976; 29 (1-2): 79-96.
7. Avman N, Özkal E, Gökben B. Spinal arteriovenöz malformasyon ve anevrizma. 13. *Ulusal Psikiyatri ve Nörolojik Bilimler Kongresi Kitabı*, 1977, Ankara, S: 290-295
8. Avman N, Özkal E, Şenveli E. Spinal anjiomlar ve mikroteknik. *Nöroloji* 1978; 9 (1): 53-60.
9. Avman N, Özkal E, Gökben B. Aneurysm and arteriovenous malformation of the spinal cord. *Surg Neurol* 1979; 11 (1):5-6.

- 
10. Avman N, Özkal E, Erdoğan A. Microsurgical removal of anterolateral spinal lesions. *J Microsurg* 1982; 3 (3): 176-179.
  11. Avman N, Taşçıoğlu A, Egemen N, Naderi S. Vertebral postero-antero-lateral dekompreşyon. *Türk Nöroşirürji Dergisi* 1989; Ek-1: 95-96.
  12. Başol K, Kanpolat Y, Cordan T, Avman N. Diskografi ve diskografinin nöroşürjideki yeri. *Ankara Üniversitesi Tıp Fakültesi Mecmuası* 1972; 25 (3): 419-427.
  13. Buharalı Z, Karadayı A, Cordan T, Avman N. Disk hernilerinin cerrahi tedavisi (cerrahi olarak tedavi edilen 295 vakanın değerlendirilmesi). *Ankara Üniversitesi Tıp Fakültesi Mecmuası* 1971; 24 (5): 910-919.
  14. Çağlar Ş, Naderi S. Prof. Dr. Nurhan Avman ve Spinal cerrahi. *Spinal* 2005; 29: 26-27.
  15. Dinçer C, Avman N, Gökulp HZ, Arasıl E, Kanpolat Y, Erdoğan A, Taşçıoğlu A, Naderi S. Pediatric spinal tumors. *Turkish Neurosurgery* 1989; Suppl.-1: 17-19.
  16. Egemen N, Avman N, Gökulp H, Arasıl E, Kanpolat Y, Erdoğan A, Naderi S. Spinal araknoiditler. *Nöroloji* 1988; 16 (1): 89-97.
  17. Egemen N, Gökulp HZ, Avman N, Arasıl E, Kanpolat Y, Deda H, Naderi S, Ercengiz K. Congenital spinal cord tumors. *Turkish Neurosurgery* 1989; Suppl. 1: 20-22.
  18. Egemen N, Ertürk AR, Avman N, Gökulp HZ, Arasıl E, Kanpolat Y, Erdoğan A, Naderi S. Spinal neurofibromas. *Turkish Neurosurgery* 1989; Suppl.-1: 23-24.
  19. Egemen N, Avman N, Gökulp HZ, Arasıl E, Kanpolat, Ahmet Erdoğan, Sait Naderi. Management of cervical radiculopathy: *Turkish Neurosurgery* 1989; Suppl.-1: 42-43.
  20. Egemen N, Avman N, Gökulp HZ, Arasıl E, Kanpolat Y, Erdoğan A, Taşçıoğlu A, Dinçer C, Naderi S, Doğan A. Osteojenik kord basıları. *Türk Nöroşirürji Dergisi* 1989; Ek-1: 112-113.
  21. Gökulp HZ, Avman N, Arasıl E, Erdoğan A, Naderi S, Balım T. Servikal travmalarda tutum. *Türk Nöroşirürji Dergisi* 1989; Ek-1: 77-78.
  22. Karadayı A, Avman A. Disk hernilerinin cerrahi tedavisinde negatif miyelografinin değerlendirilmesi. *Ege Üniversitesi Tıp Fakültesi Mecmuası* 1966; 5 (1): 65-68.
  23. Karadayı A, Avman N, Özdamar N. Baziller impresyon (platybasia) teşhis ve tedavisi. *Nöropsikiatri Arşivi* 1970; 7 (1): 1-10.
  24. Naderi S, Zileli M. Türkiye'de spinal füzyonun tarihi. *J Turkish Spinal Surgery* 2001; 12: 54-59.
  25. Naderi S. Prof. Dr. Cemil Topuzlu (1866-1958) ve spinal cerrahi. *J Turkish Spinal Surgery* 2001; 12: 105-109.
  26. Naderi S. Prof. Dr. Nurhan Avman'in Bibliyografyası: *Nörol Bil D* 2003; 20:1: <http://www.med.ege.edu.tr/norolbil/> 2003/ NBD 22303.htm
  27. Naderi S. Prof. Dr. Mim Kemal Öke (1884-1955) ve nöroşürji. *Tıp Tarihi Araştırmaları* 2003; 11: 127-130.
  28. Naderi S. Türk nöroşürji tarihinden bir kesit: Dr. Abdülkadir Cahit Tuner (1892-1980). *Tıp Tarihi Araştırmaları* 2003; 11: 131-137.
  29. Naderi S, Erbengi A. History of neurosurgery and neurosurgical applications in Turkey. *Surg Neurol* 2005; 64: S115-S122.
  30. Naderi S, Güçlü B, Yurtsever C, Berk H. Dr. Ahmet Müür Sarpyener: Pioneer in Definition of Congenital Spinal Stenosis. *Spine* 2007; 32: 606-608.
  31. Naderi S. Servikal dejeneratif disk hastalığı tarihi. In: Koç K (Ed): *Servikal dejeneratif disk hastalığı ve üst ekstremitete tuzak nöropatileri*. Türk Nöroşürji Derneği yayınları, Ankara, 2009; pp: 9-11.
  32. Naderi S, Benzel EC. History of spine surgery. In: Spine surgery. *Techniques, complication avoidance, and management*. Benzel EC (Editor). Second edition. Elsevier Saunders, Philadelphia 2012; pp: 1-21.
  33. Zileli T, Avman N. Syringomyeli. *Nöropsikiyat Arşivi*, özel kongre arşivi 1966; 75-80.